Atty. Docket No.: 02307O-121700US
Applicant: BASTIAN, Boris
Title: GENETIC CHANGES IN ATYPICAL NODULAR PROLIFERATIONS
IN CONGENITAL MELANOCYTIC NEVI
Sheet 1 of 3

Figure 1



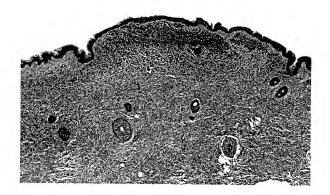

Atty. Docket No.: 02307O-121700US
Applicant: Bastian, Boris
Title: GENETIC CHANGES IN ATYPICAL NODULAR PROLIFERATIONS
IN CONGENITAL MELANOCYTIC NEVI
Sheet 2 of 3

Figure 2



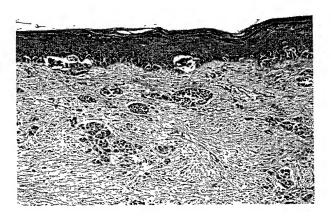

Atty. Docket No.: 02307O-121700US
Applicant: Bastian, Boris
Title: GENETIC CHANGES IN ATYPICAL NODULAR PROLIFERATIONS
IN CONGENITAL MELANOCYTIC NEVI
Sheet 3 of 3

Figure 3

